

Dr. Jawdat Sunn'a Clinic Internist & Neurologist

Jabal Amman
Bader Medical Complex

EEG REPORT

Patient: Banat Mohamad	Date of Birth: Friday, January 27, 1991
ID:	Sex: M
Referring Physician:	Date: Tuesday, February 02, 2021

Result: Left fronto-temporal slowing due to previous surgery.
no epileptiform activities seen.

Dr. Jawdat Sunn'a



Fp1
F7
T3
T3
T5
T5
O1
Fp1
F3
F3
C3
C3
P3
O1
Fp2
F8
F8
T4
T4
T6
T6
O2
Fp2
F4
F4
C4
C4
P4
P4
O2

slow

surge

LP

x 11

16

RL













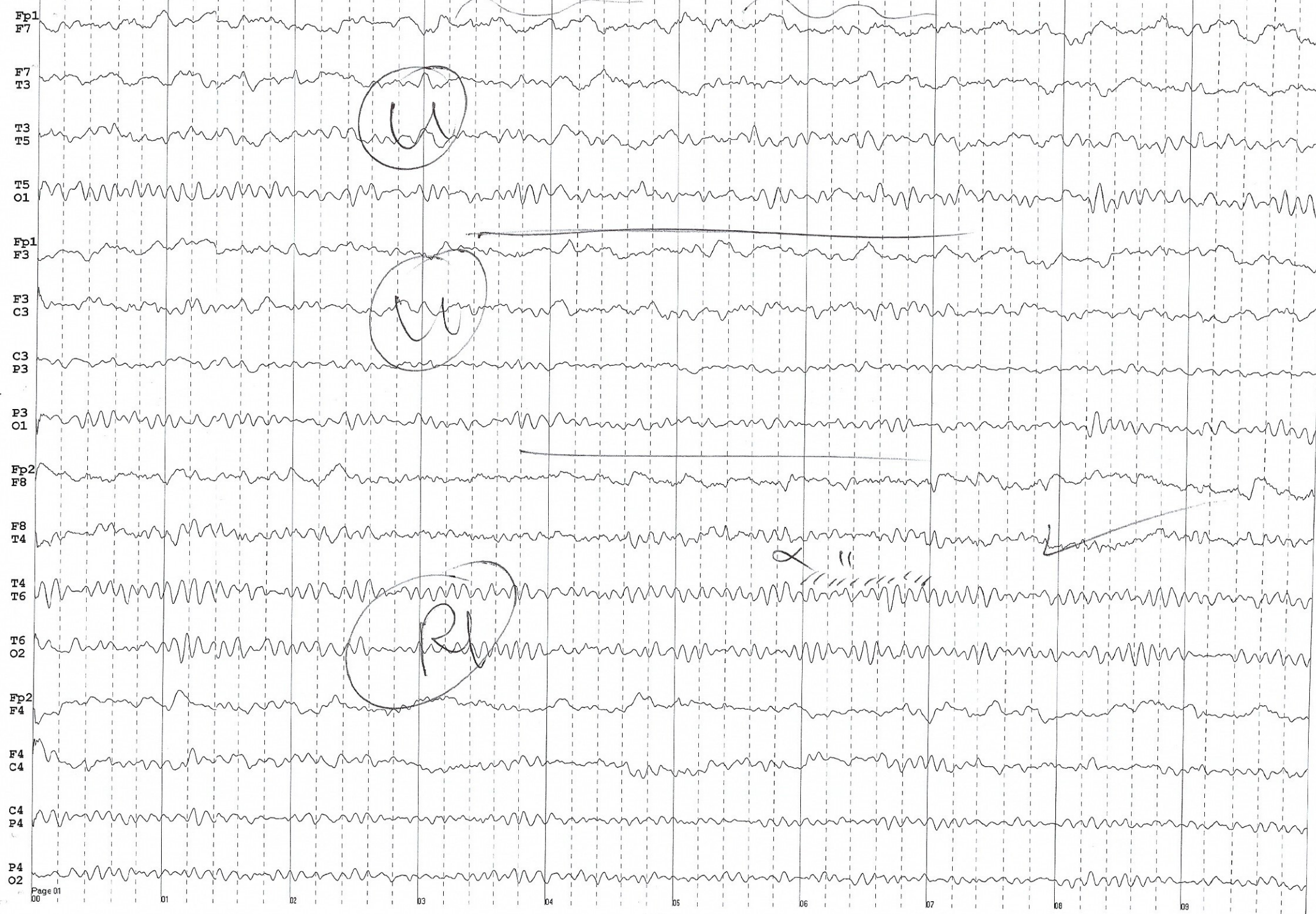

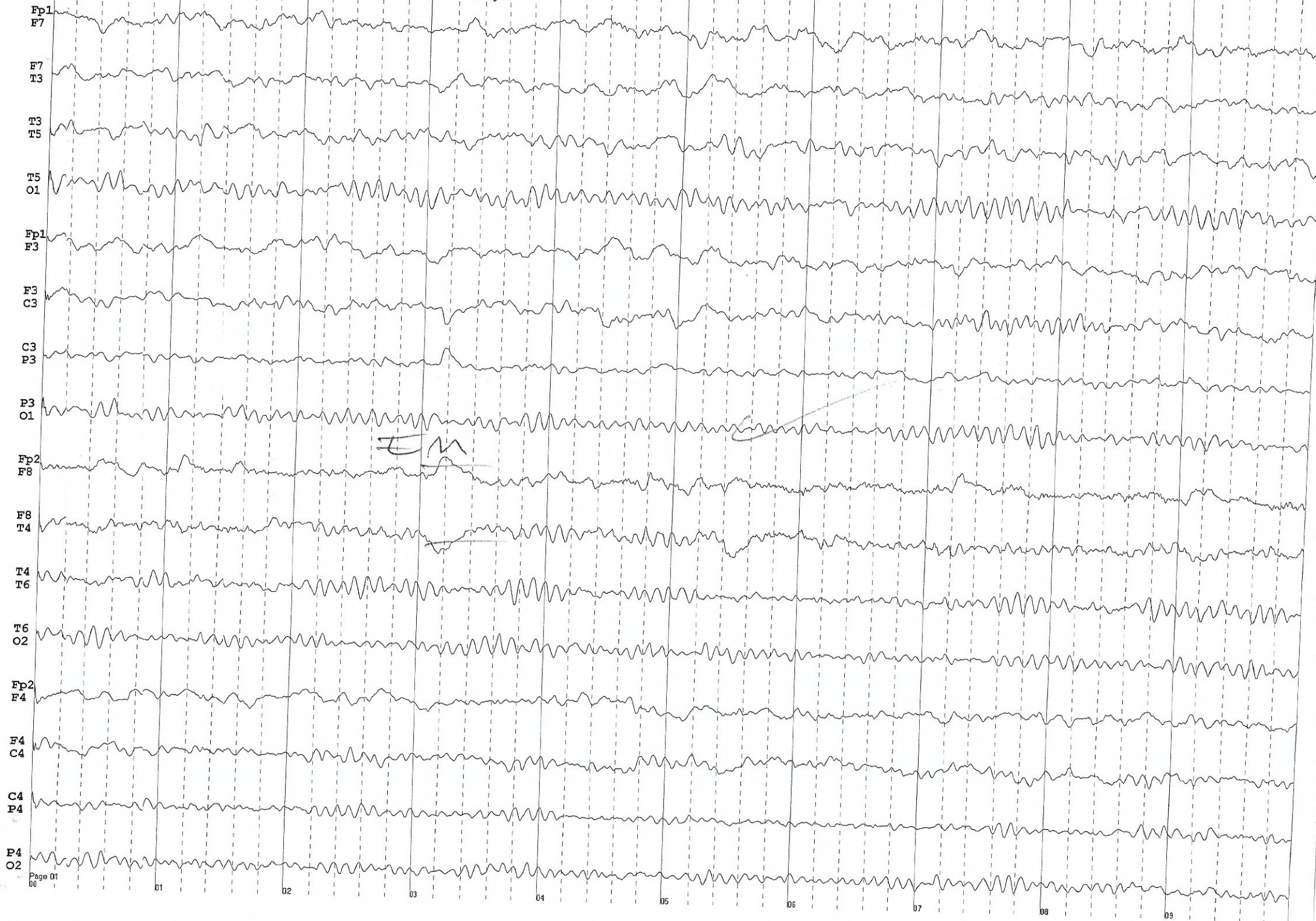

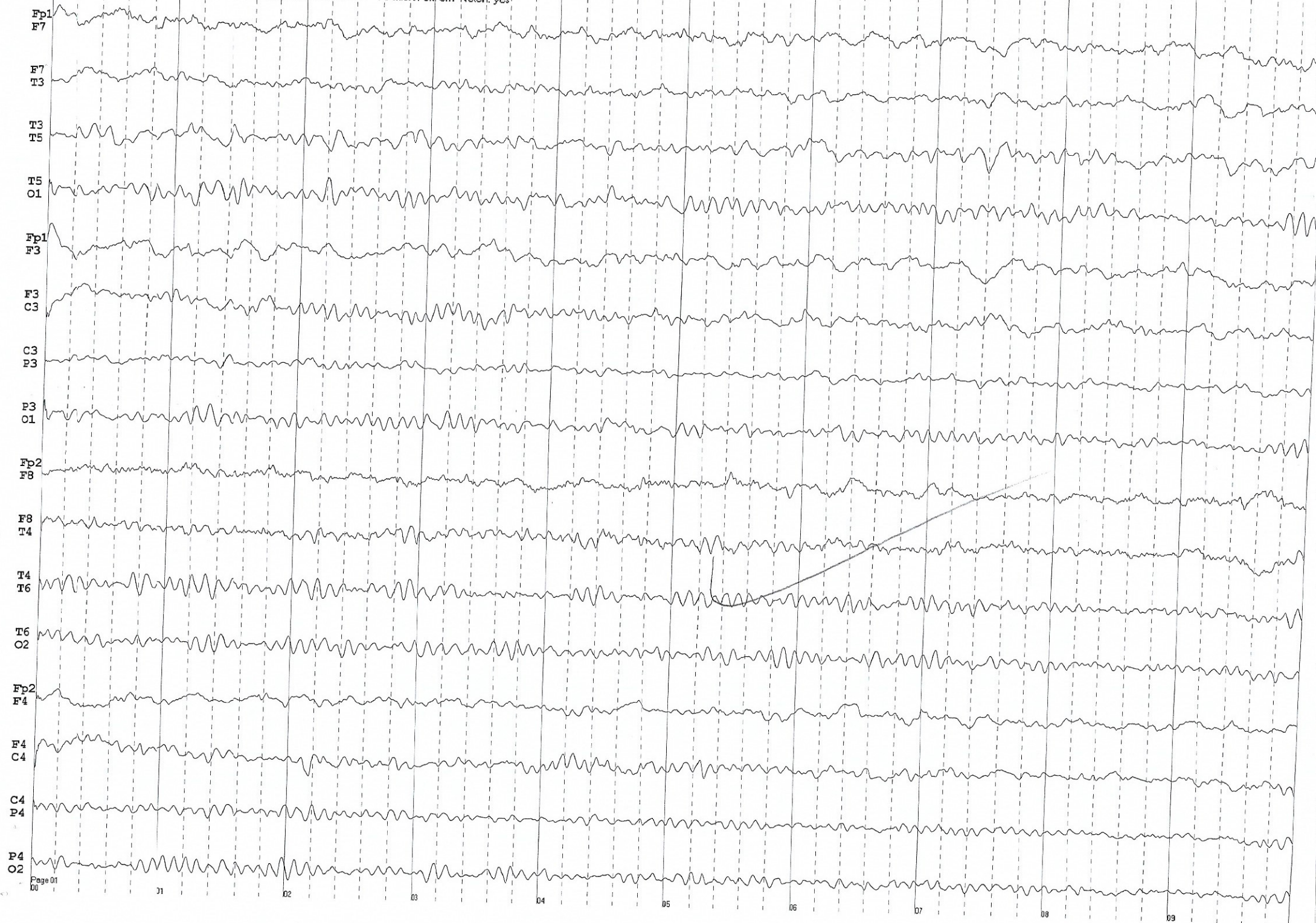

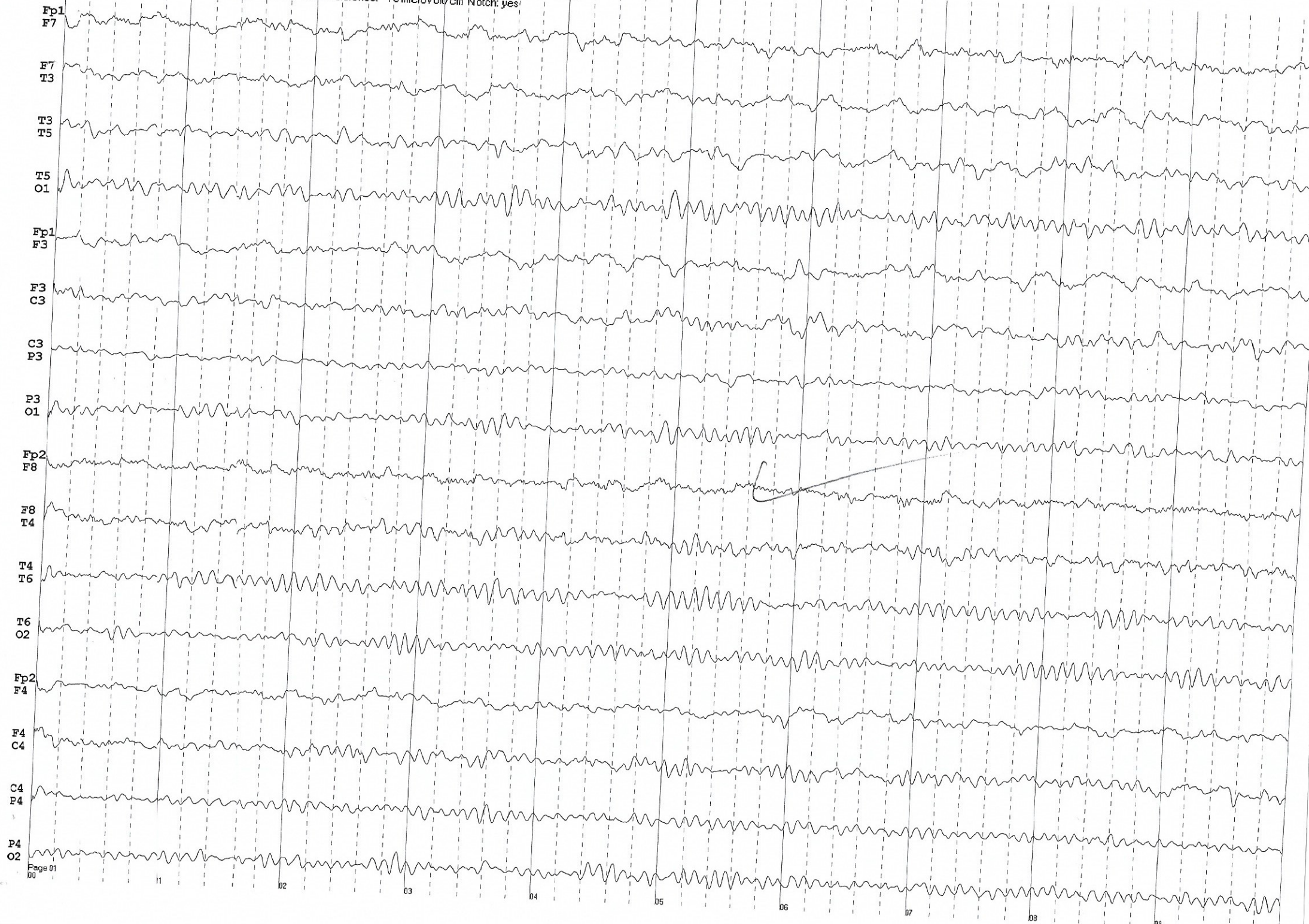

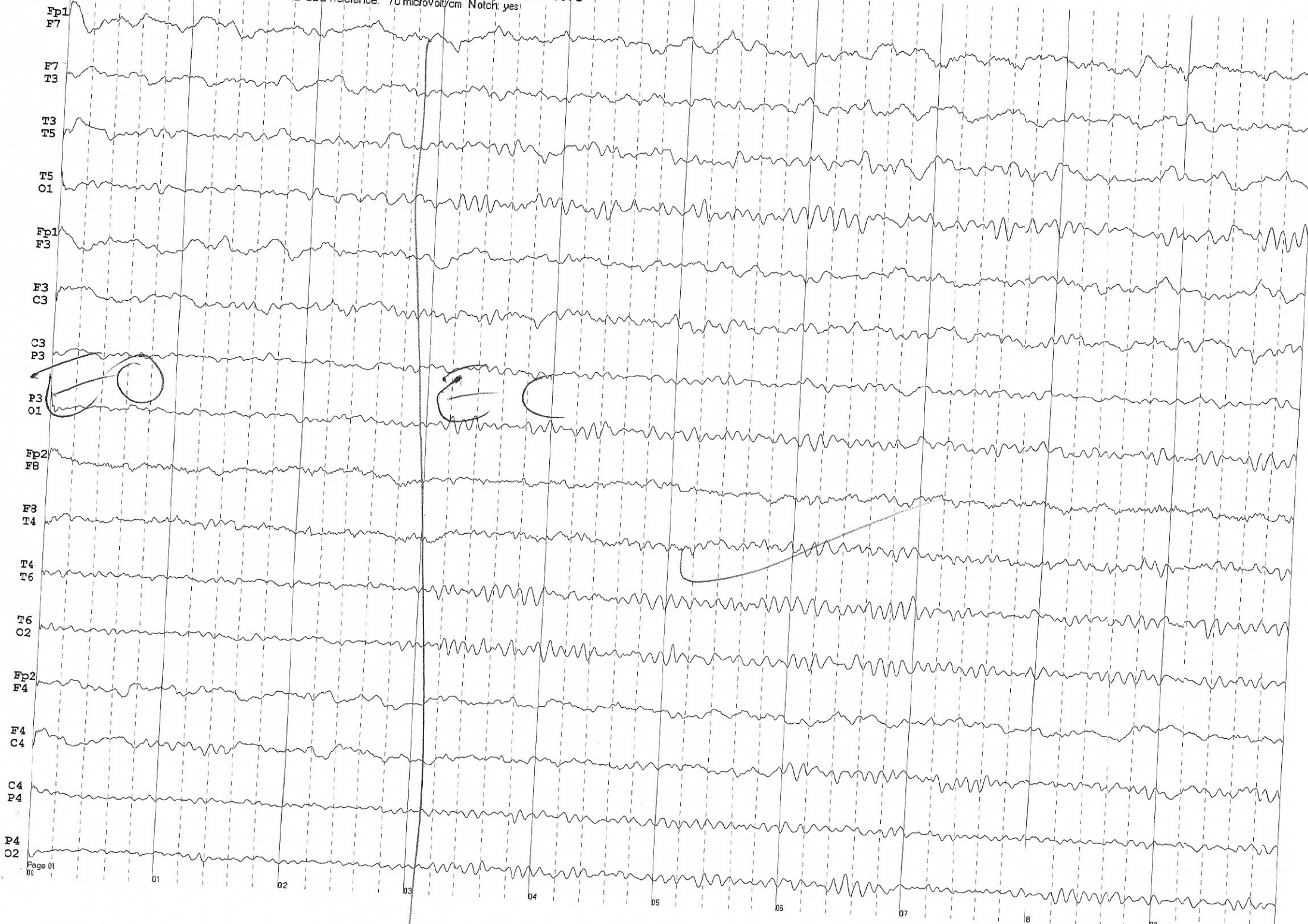

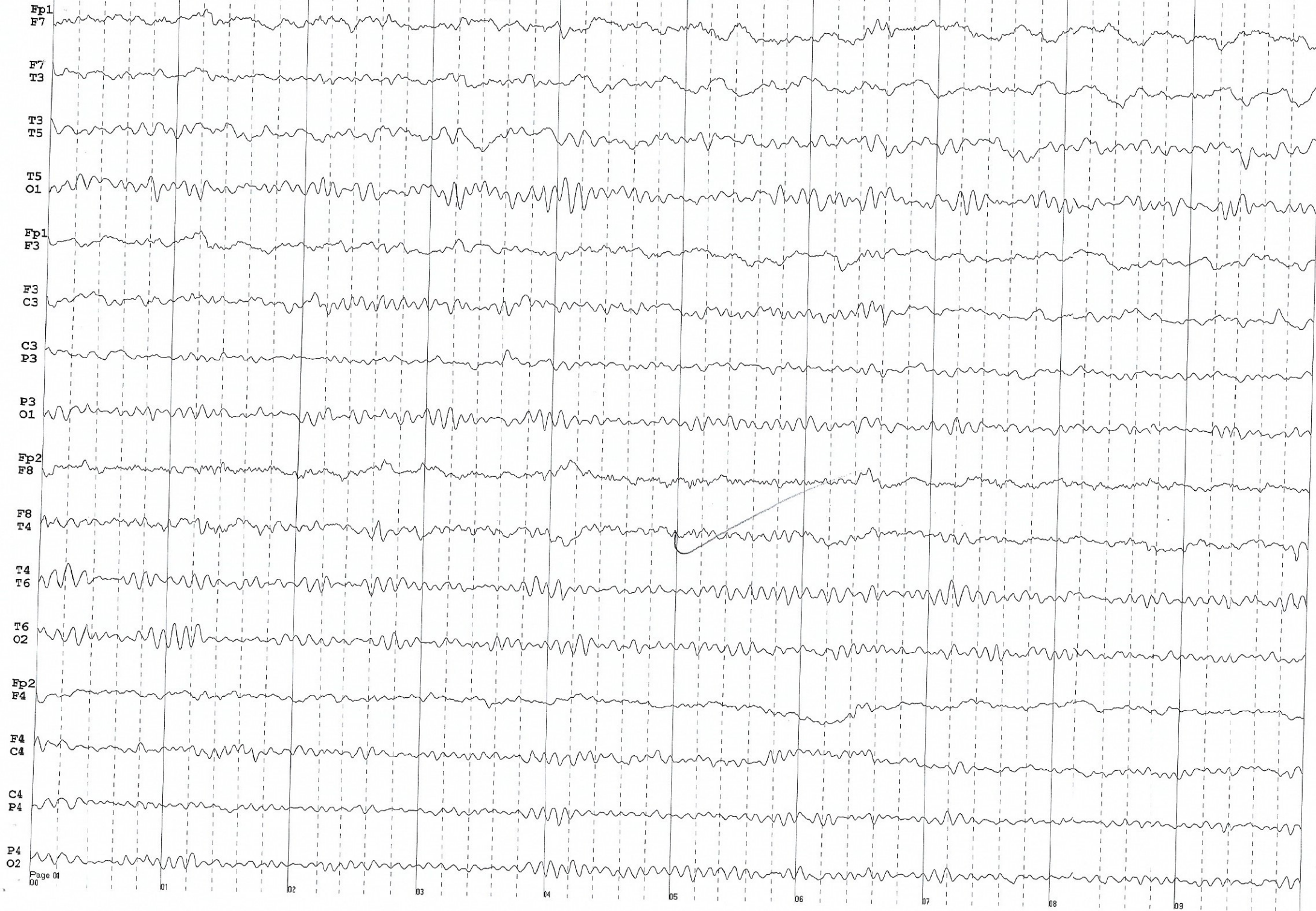

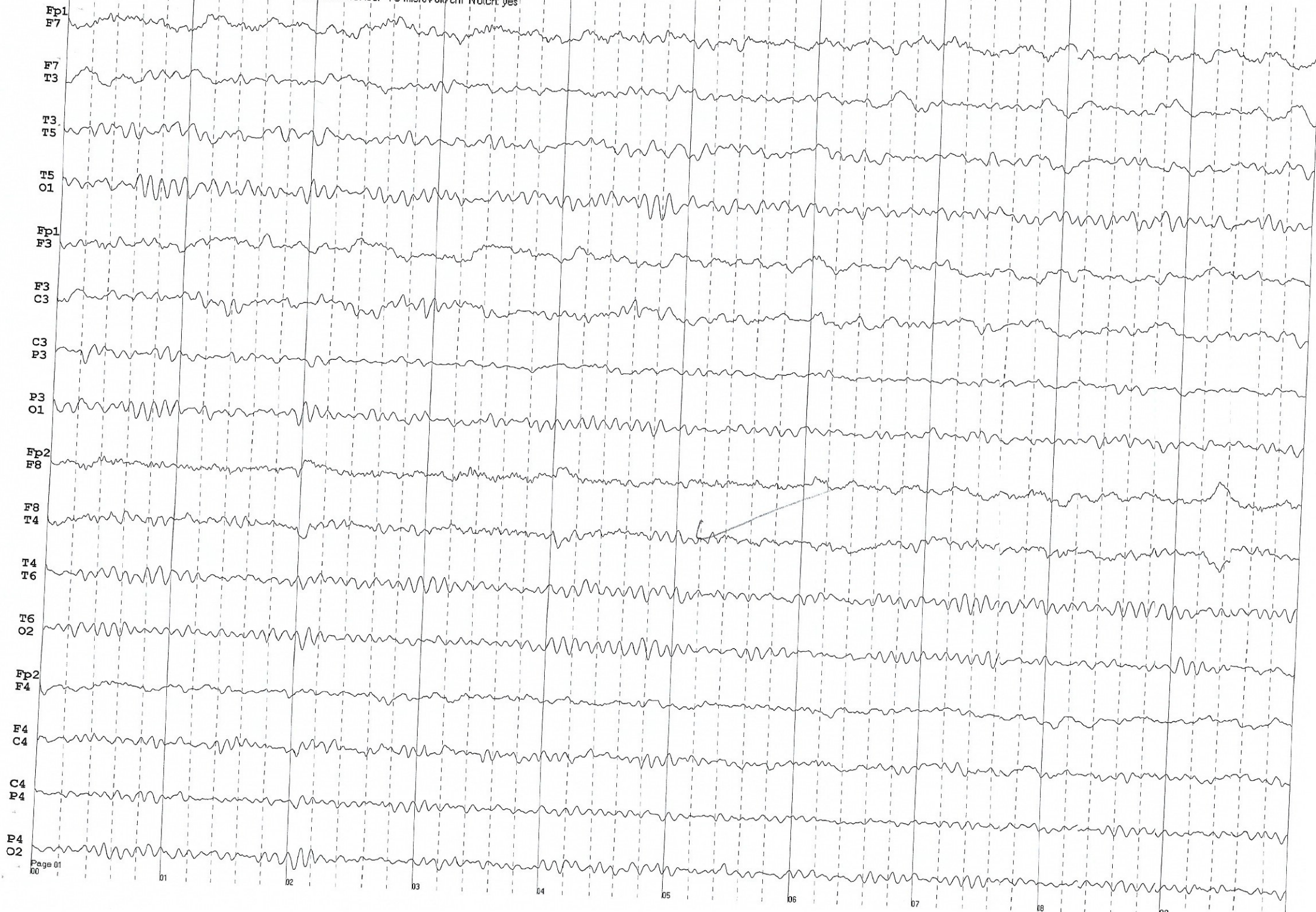

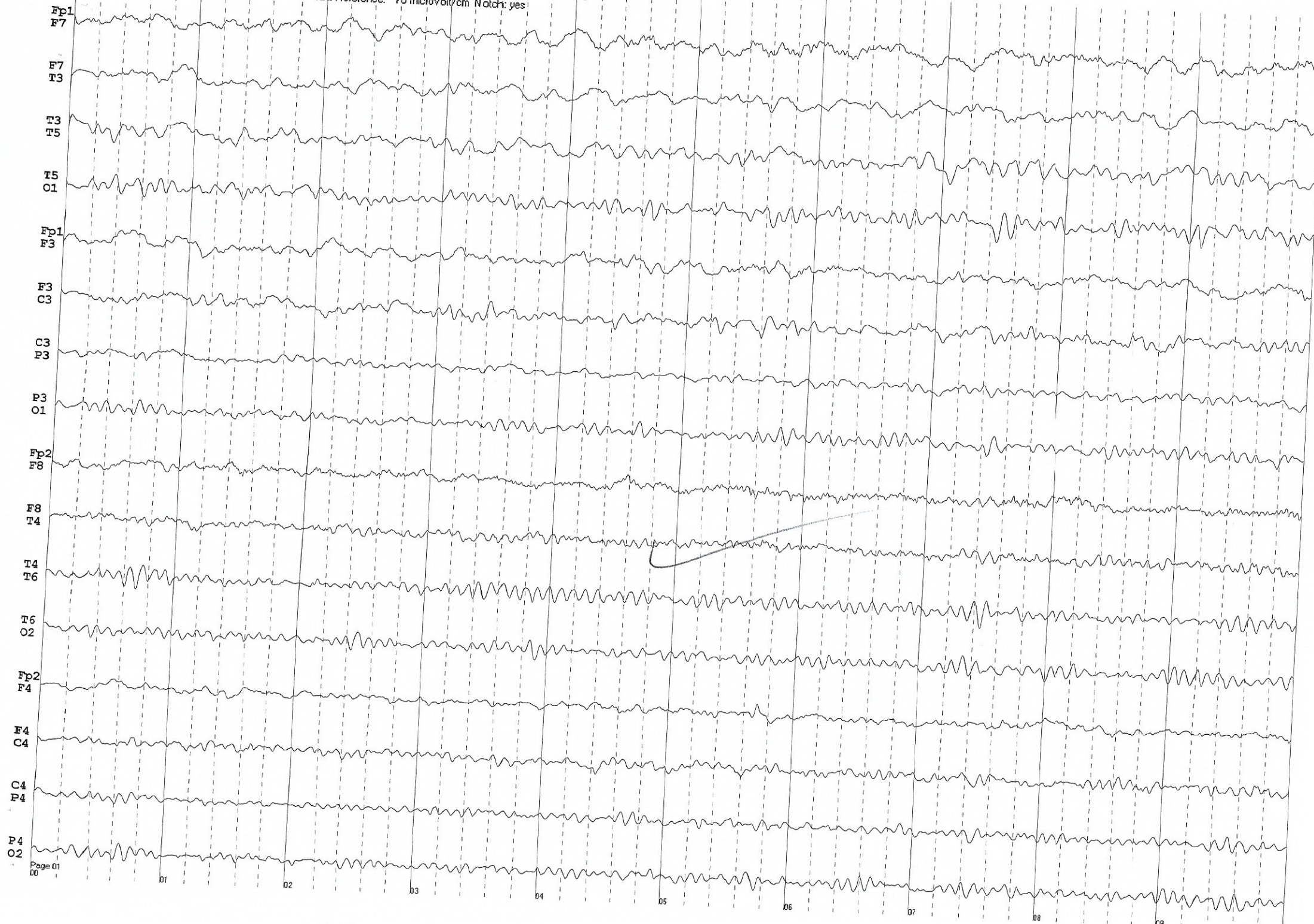

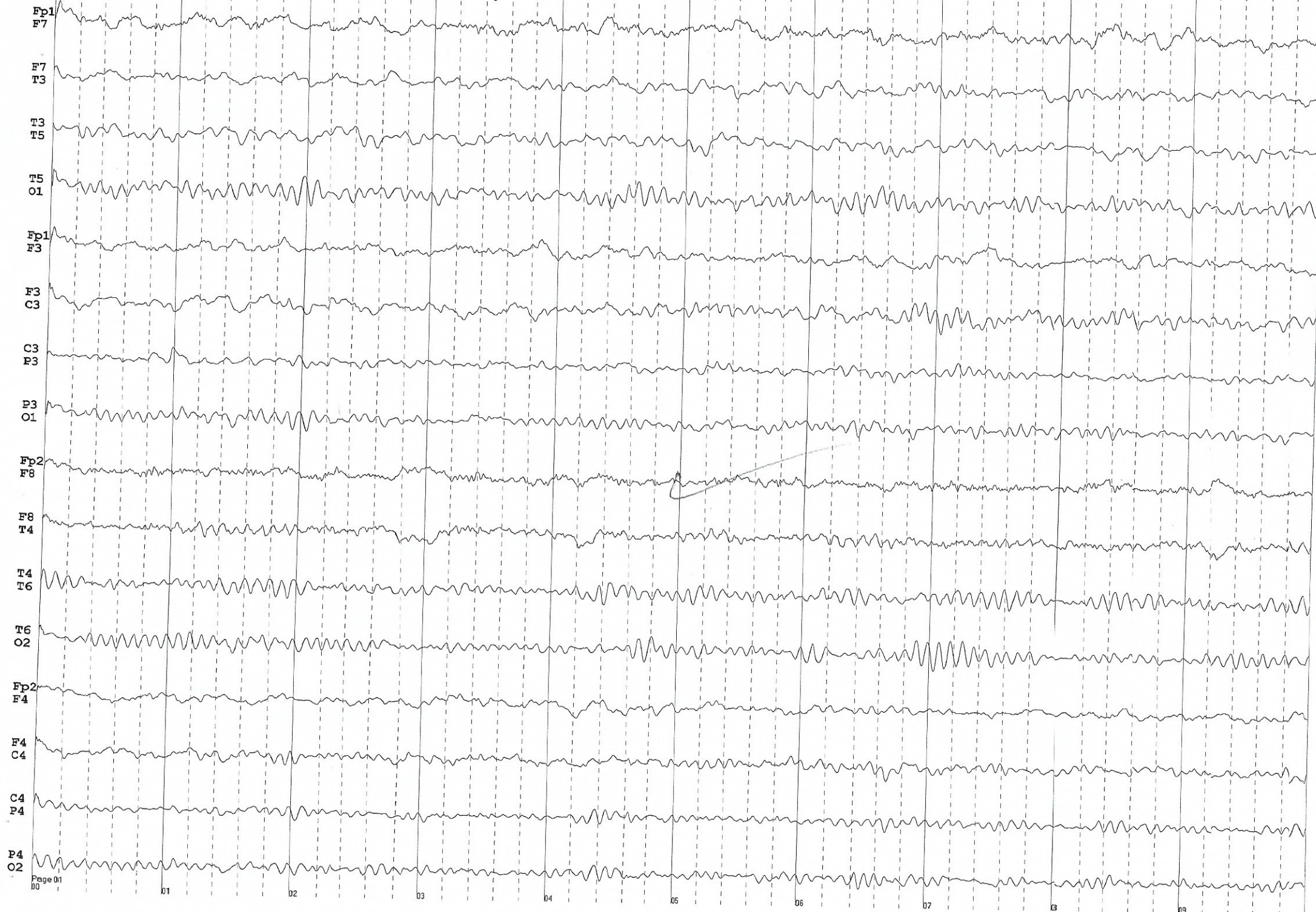

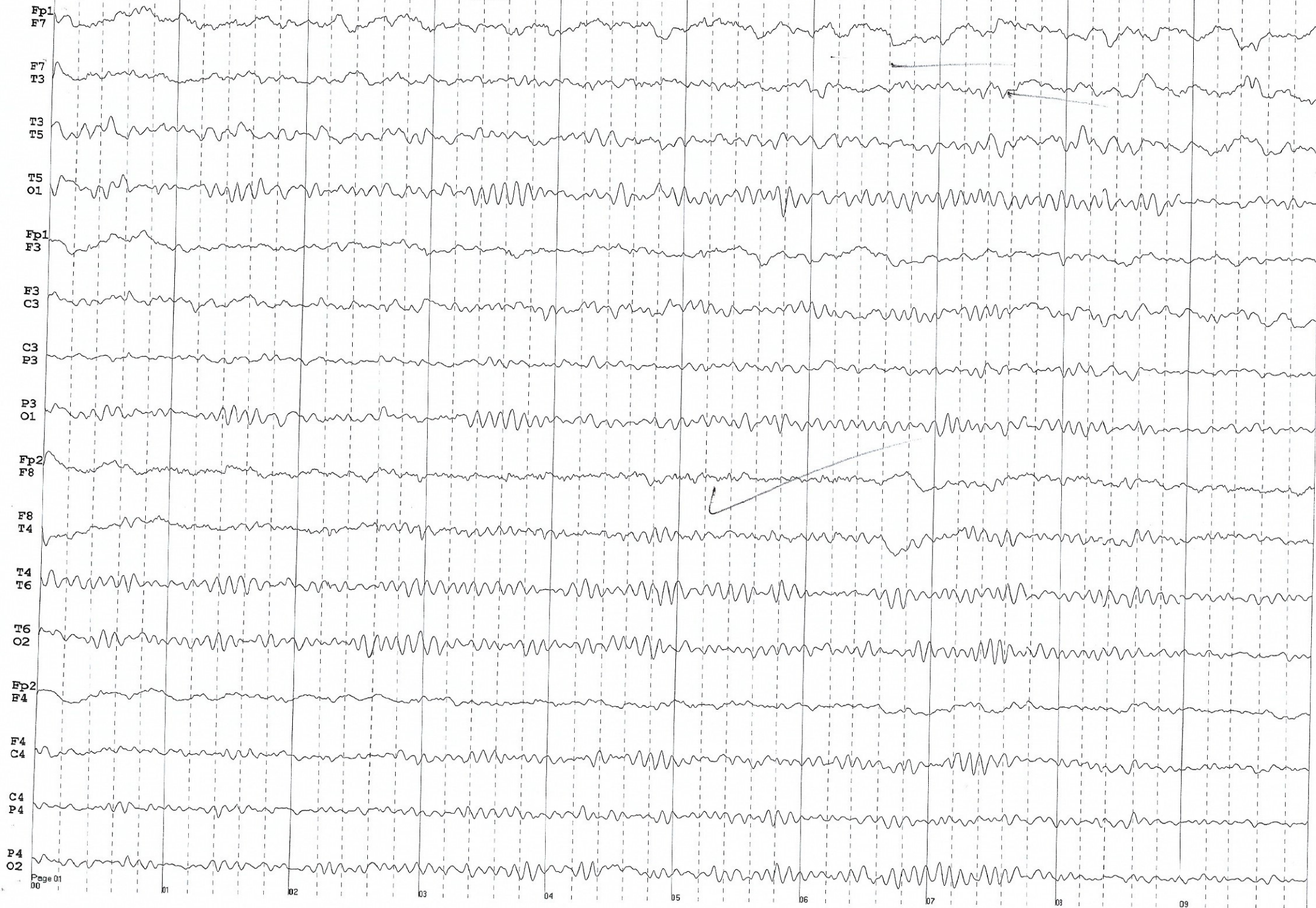

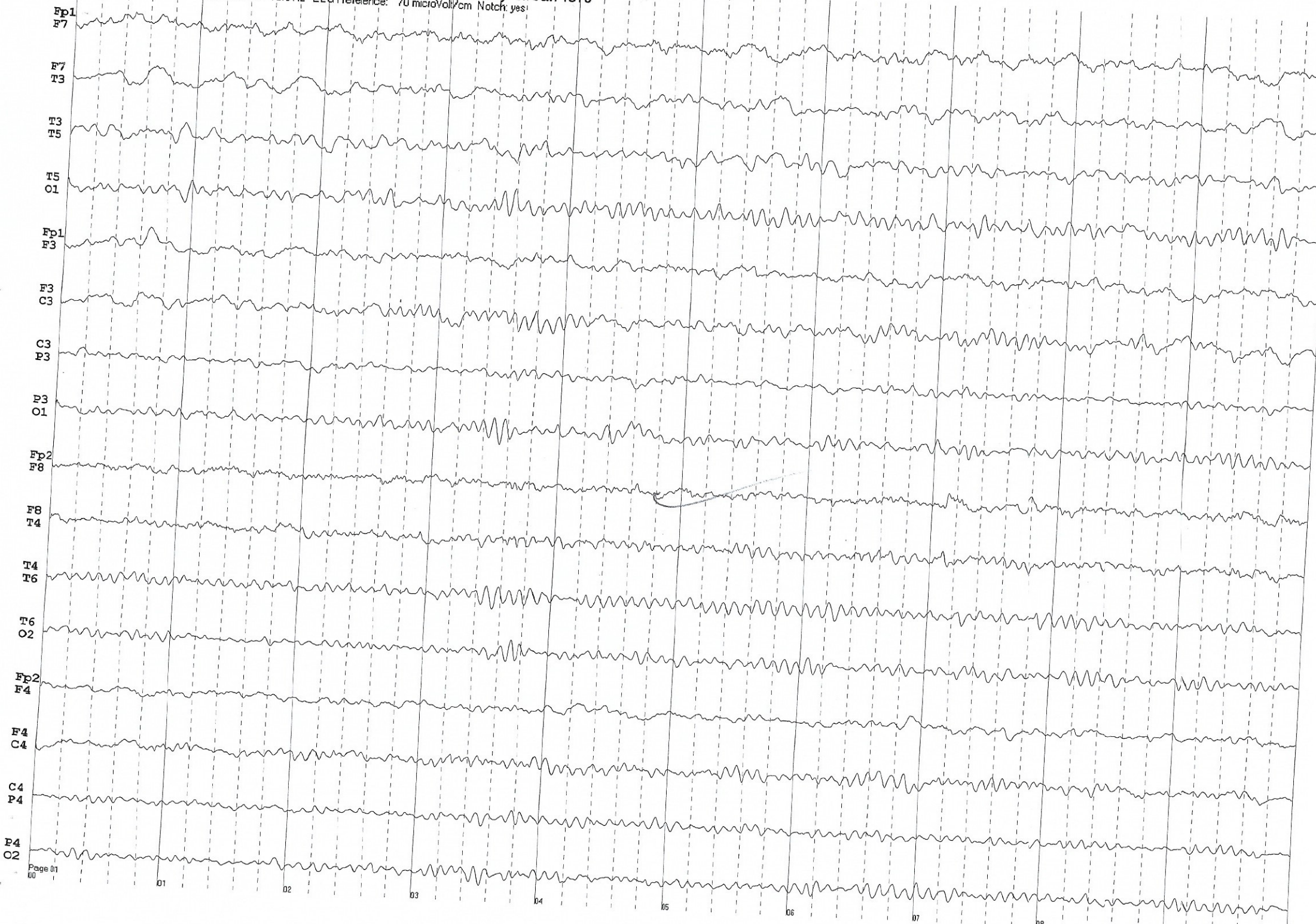

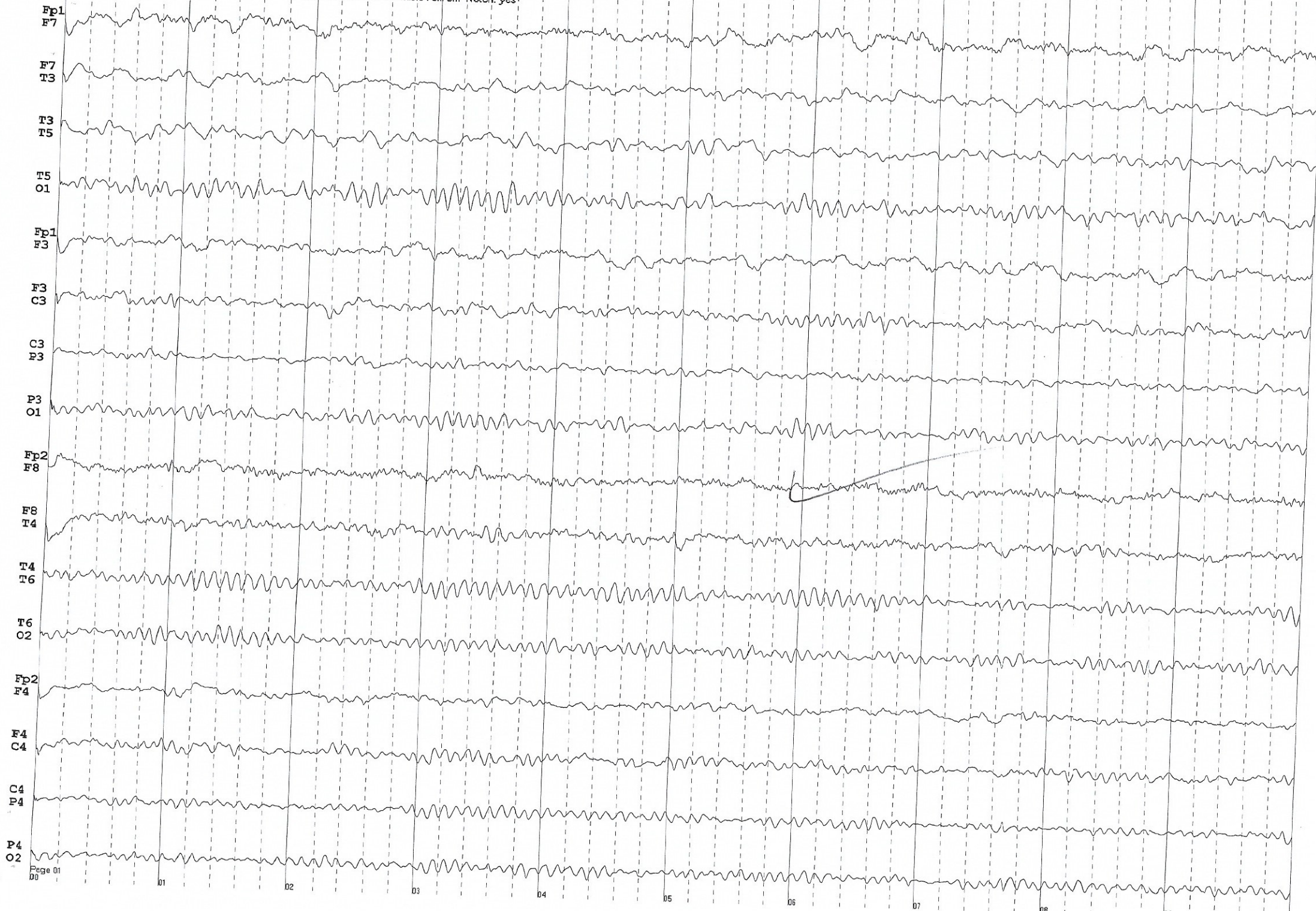

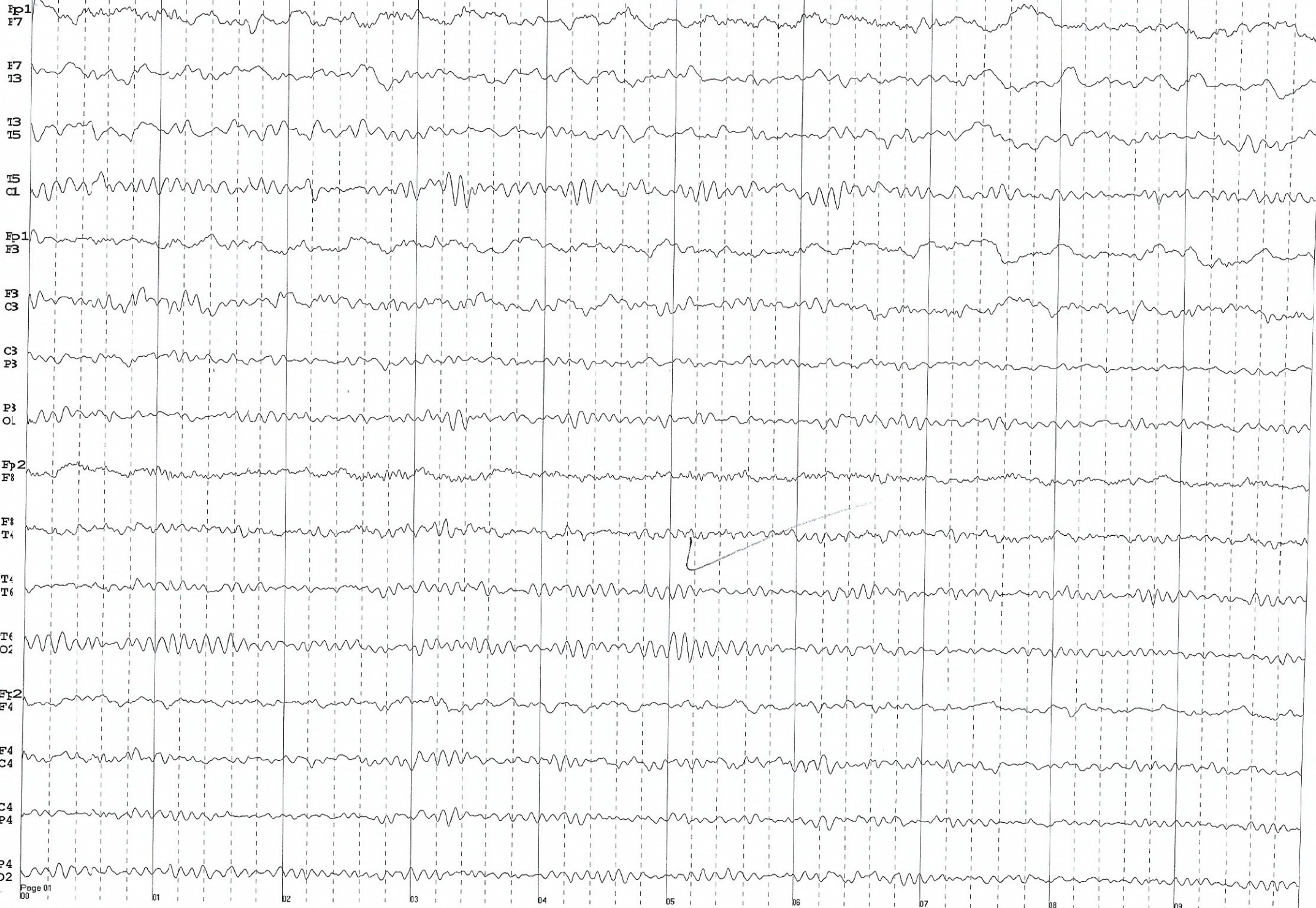

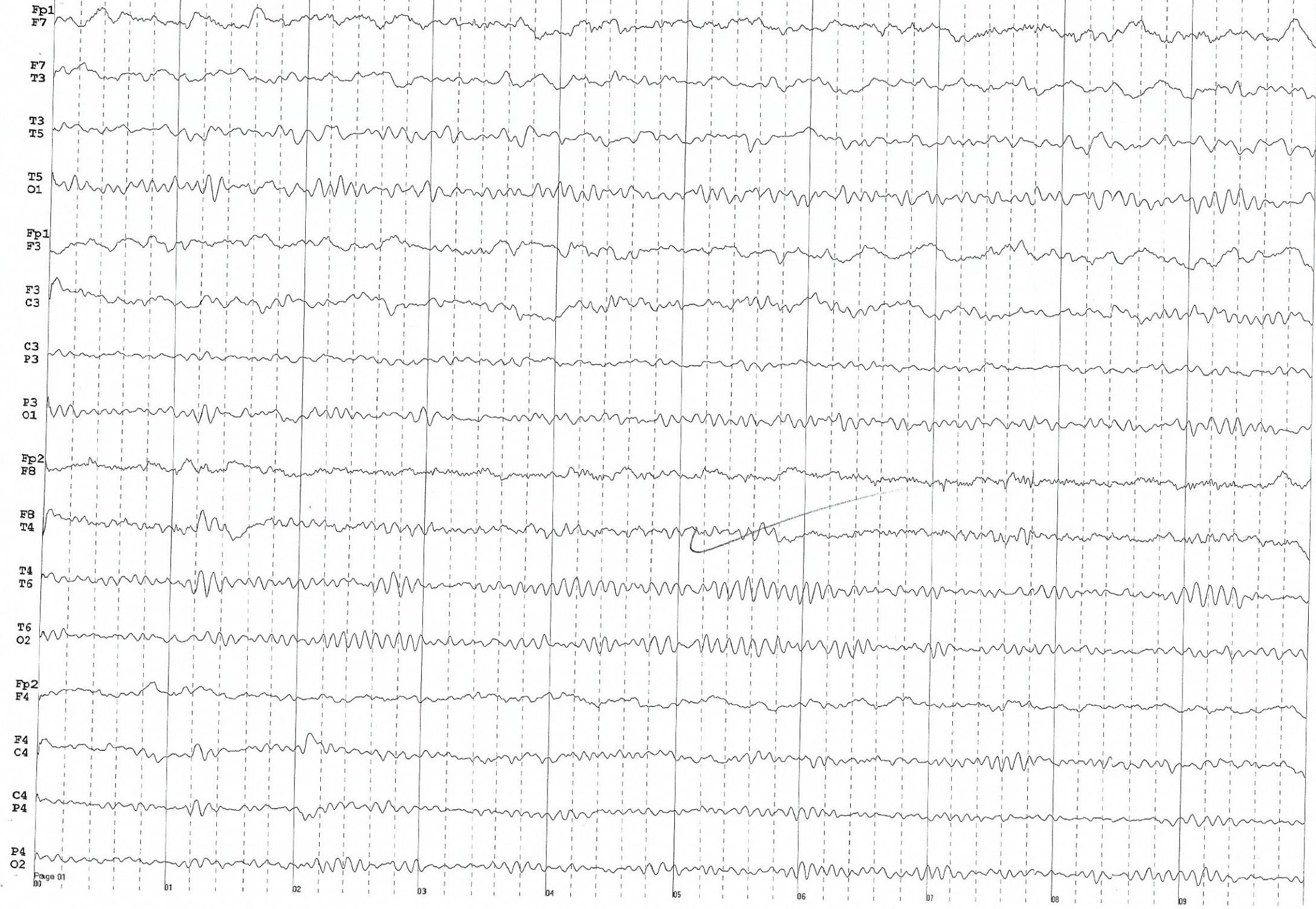

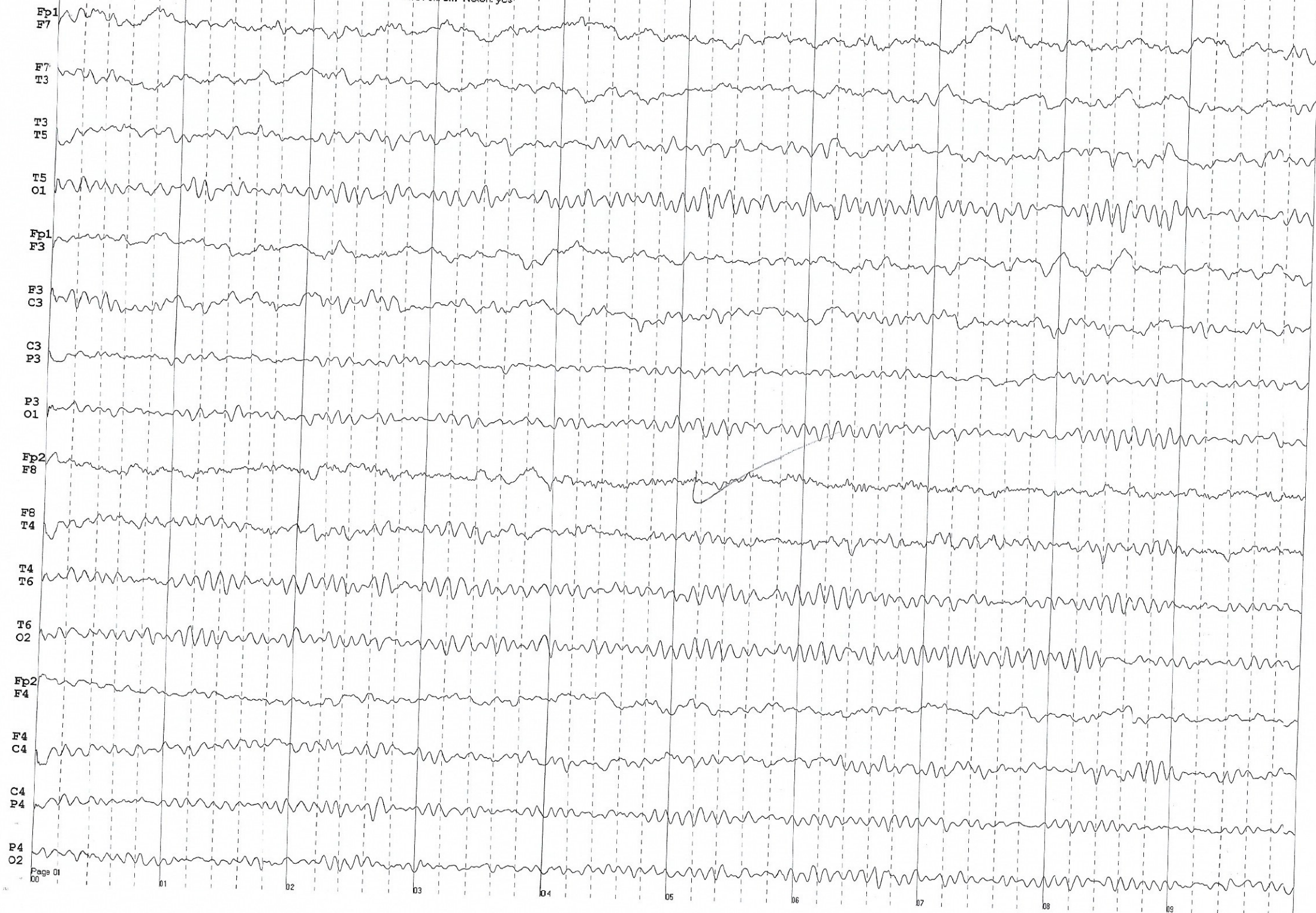

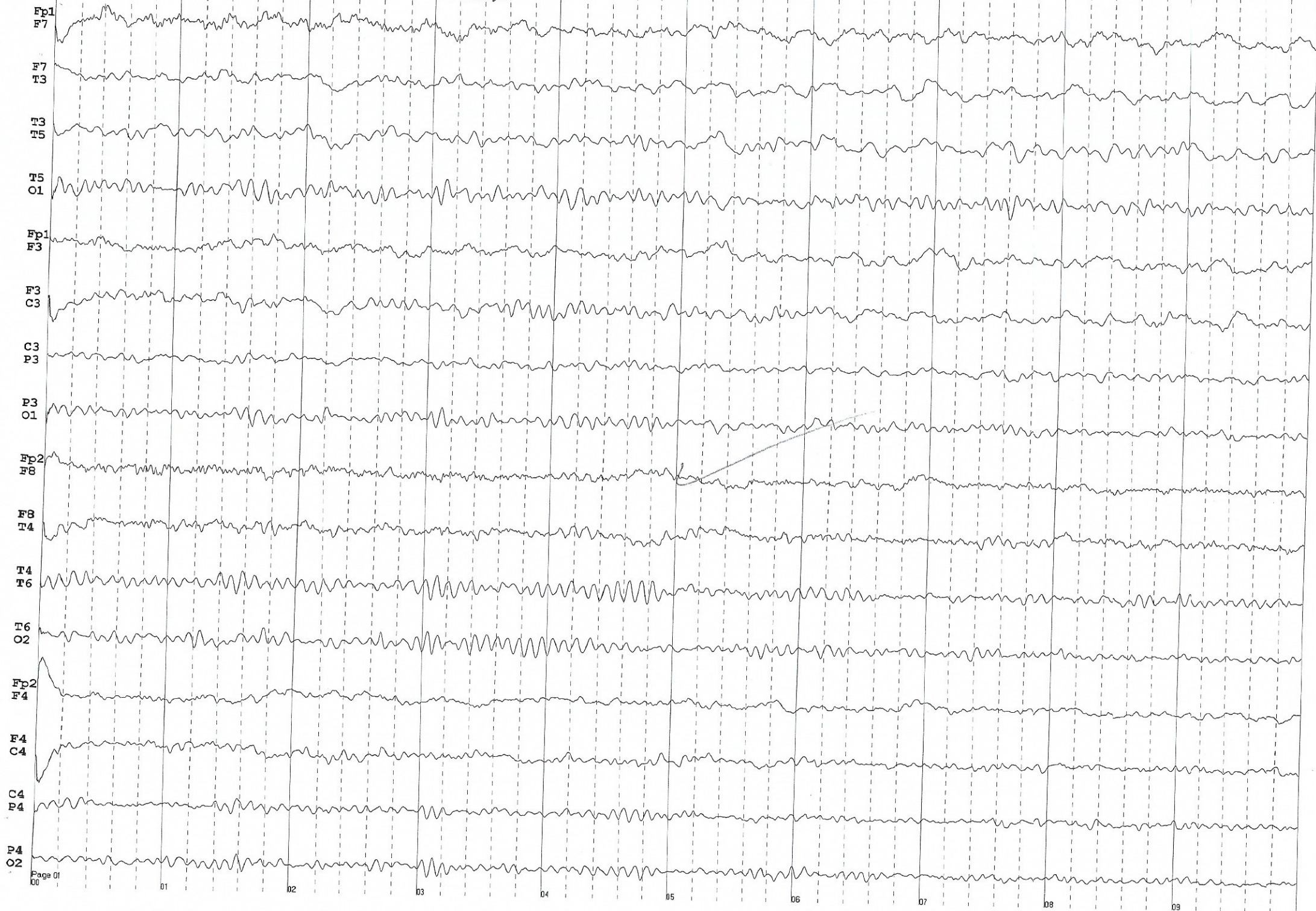

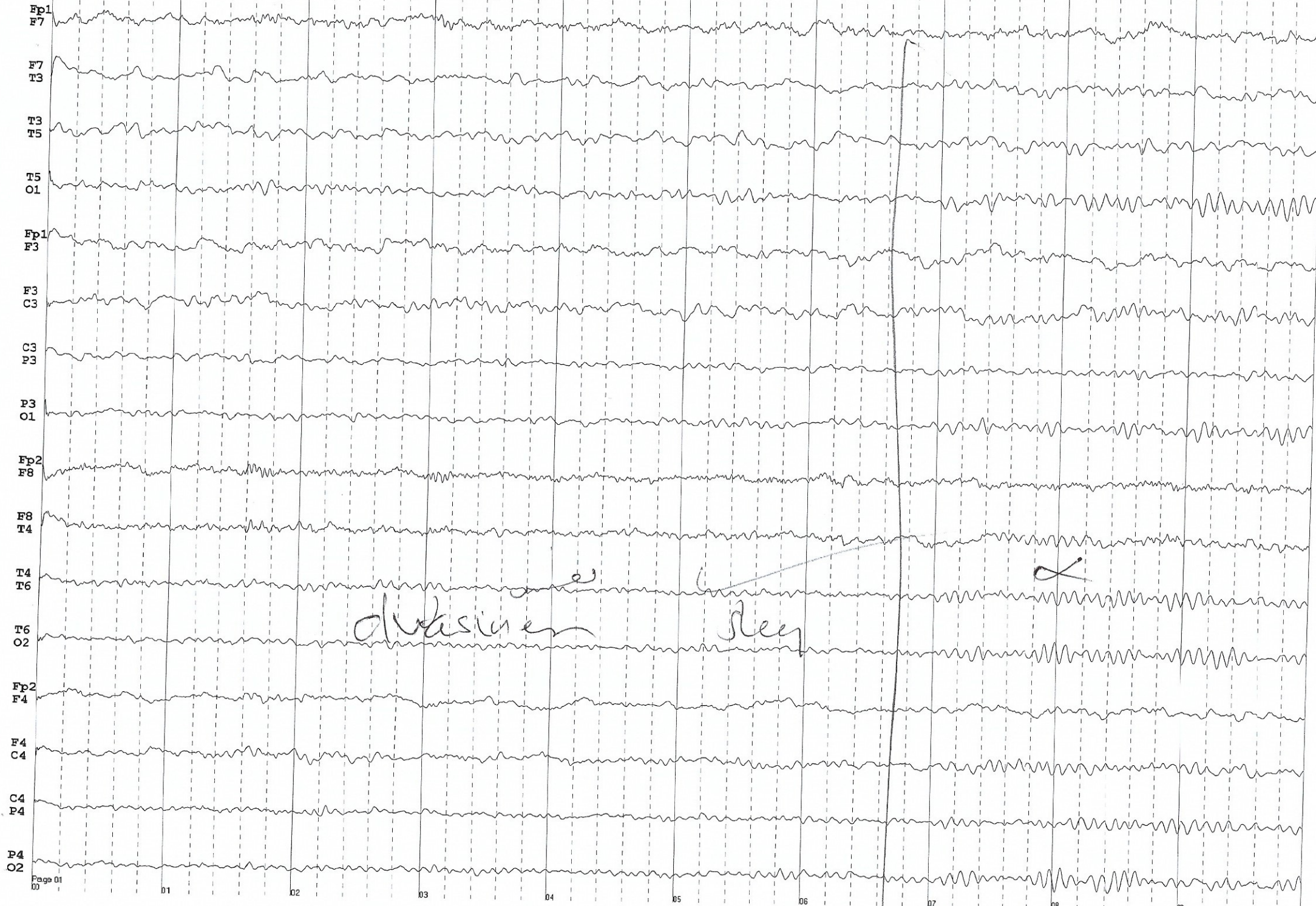

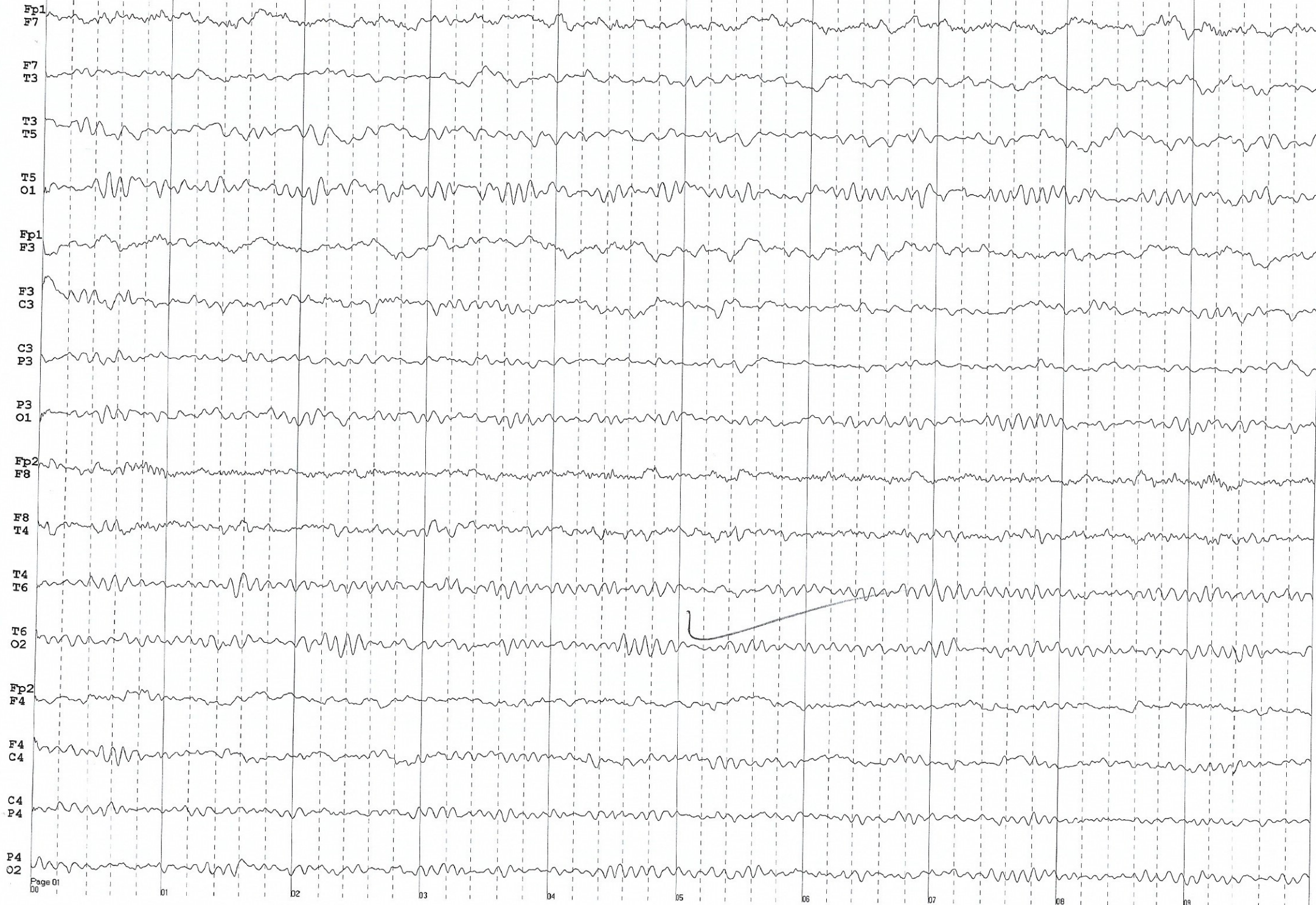

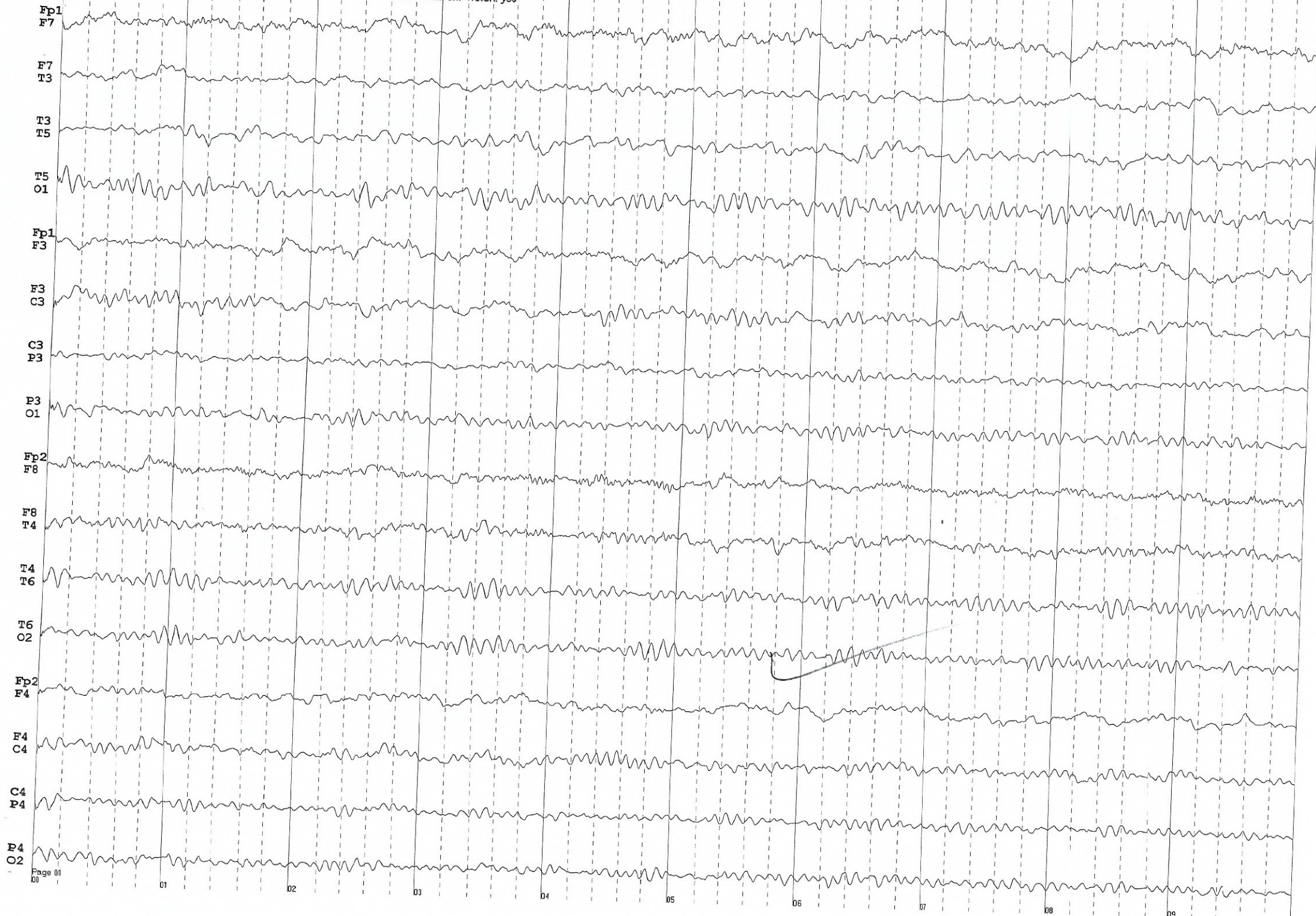

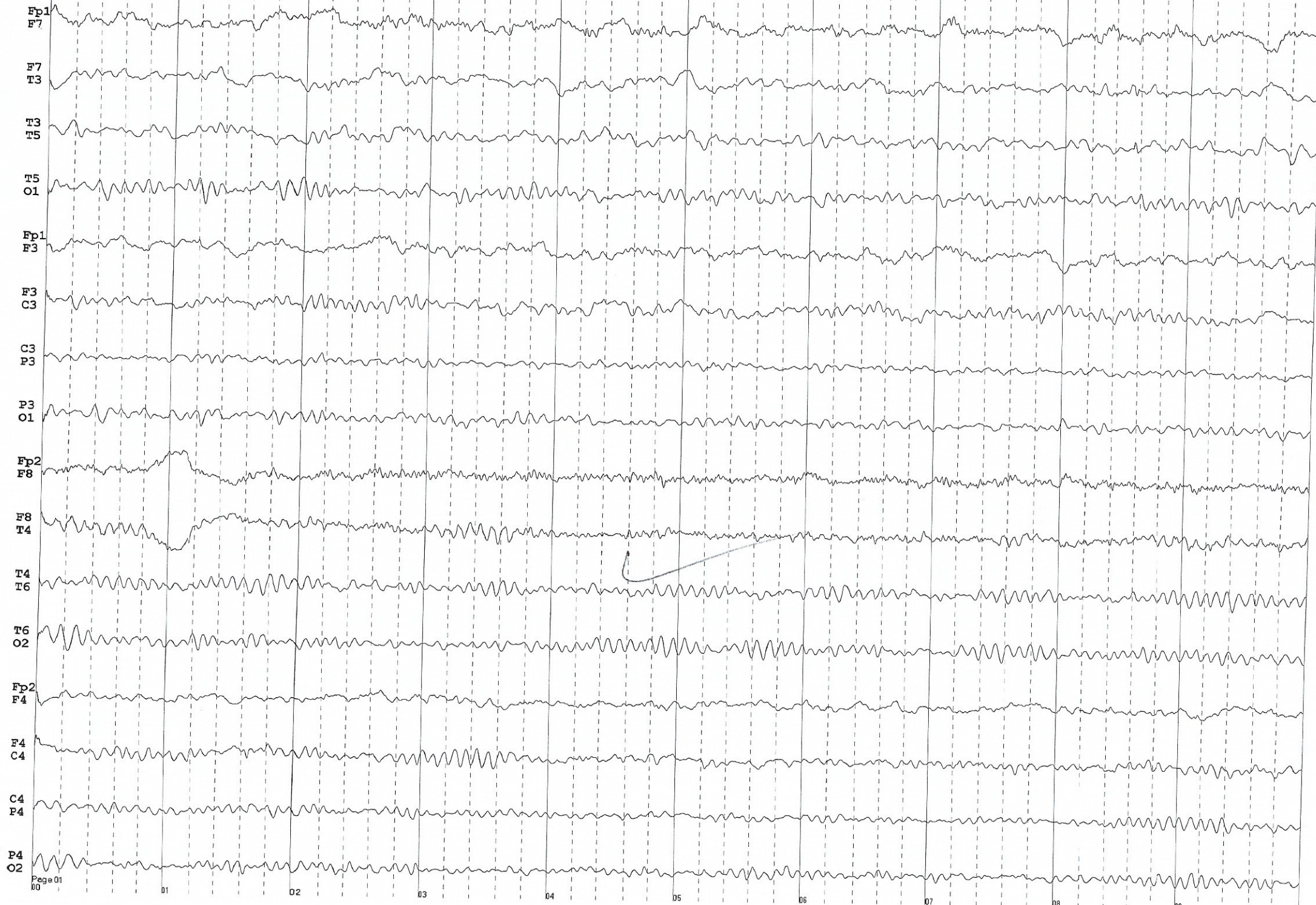

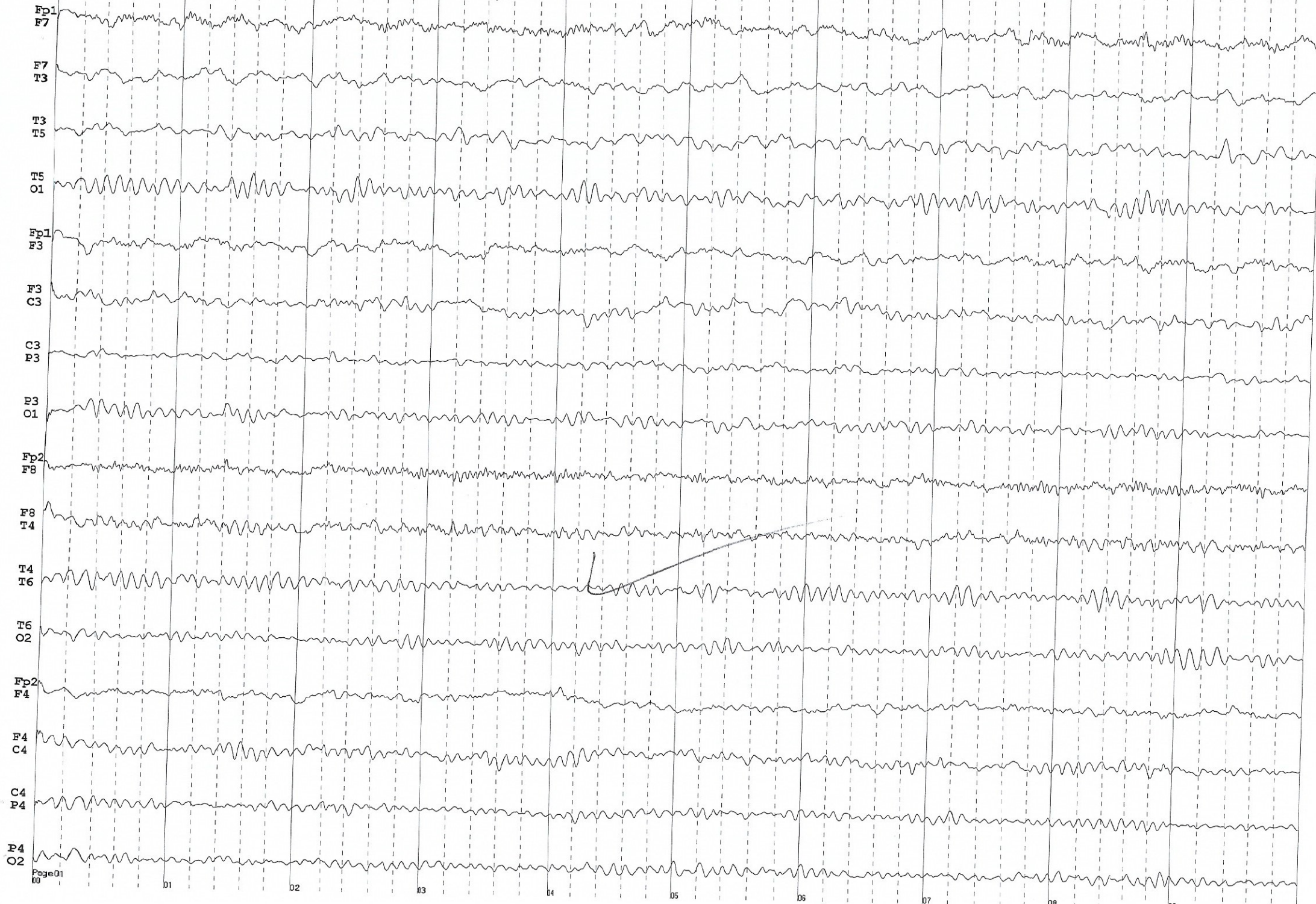

(-) Tuesday, February 02, 2021 1:39:02 PM Banat Mohamad, birthday: 27 Jan 1978
(+) High Pass Filter: 1.60 Hz Low Pass Filter: 10.0 Hz EEG Reference: 70 microVolt/cm Notch: yes



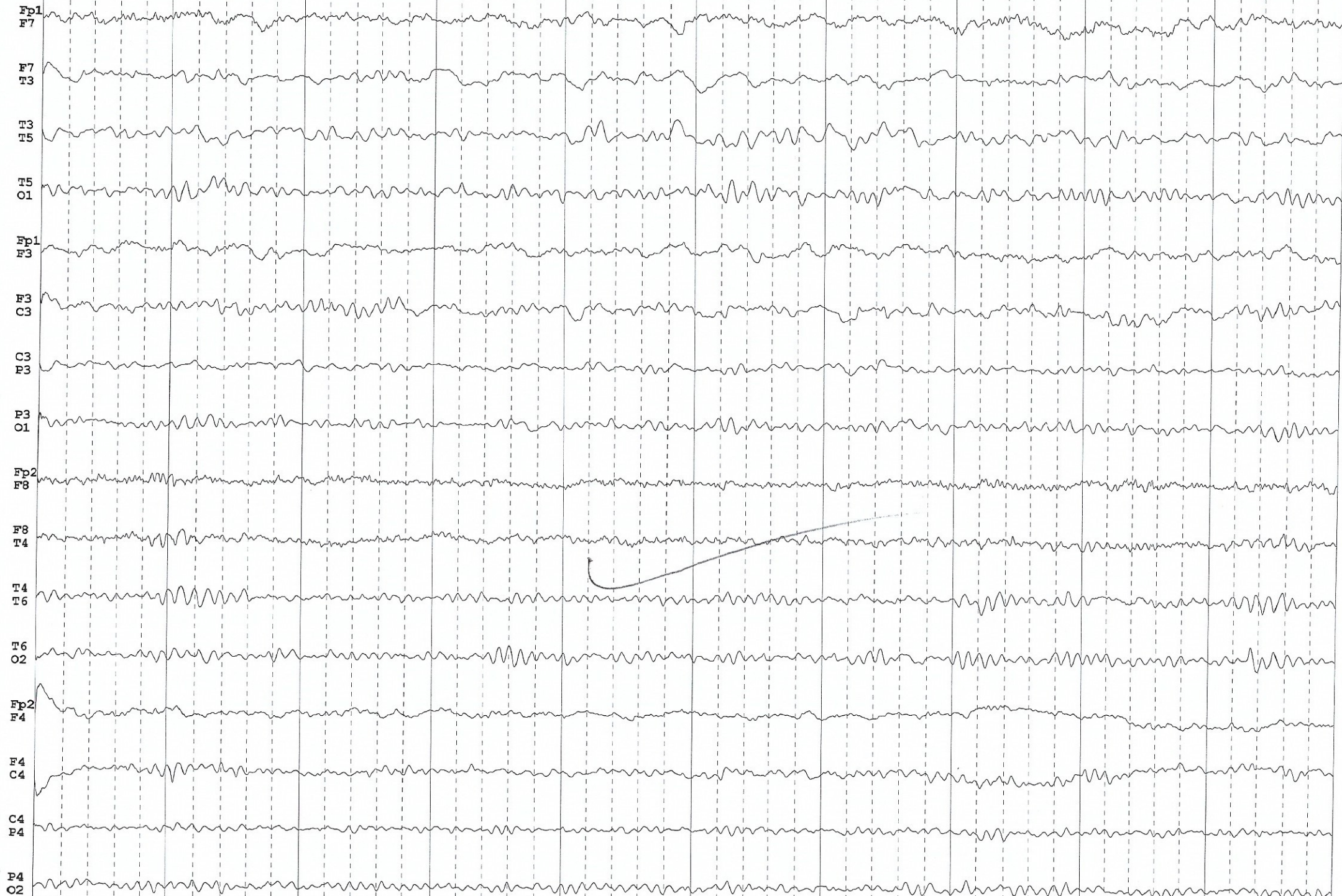

(-) Tuesday, February 02, 2021 1:39:42 PM Banat Mohamad, birthday: 27 Jan 1978
(+) High Pass Filter: 1.60 Hz Low Pass Filter: 10.0 Hz EEG Reference: 70 microVolt/cm Notch: yes



